

Demonstração de casos de linfomas de cão e gato

Marta Santos e Filipe Sampaio

Patologia Clínica

Mestrado em Medicina Interna de Animais de Companhia

U. PORTO

ICBAS INSTITUTO DE CIÊNCIAS
BIOMÉDICAS ABEL SALAZAR
**SCHOOL OF MEDICINE AND
BIOMEDICAL SCIENCES**

1

Caso #1

Gânglios linfáticos

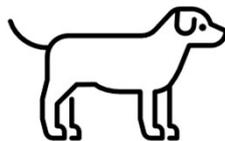

2

Caso #1

Gânglios linfáticos  

Citologia



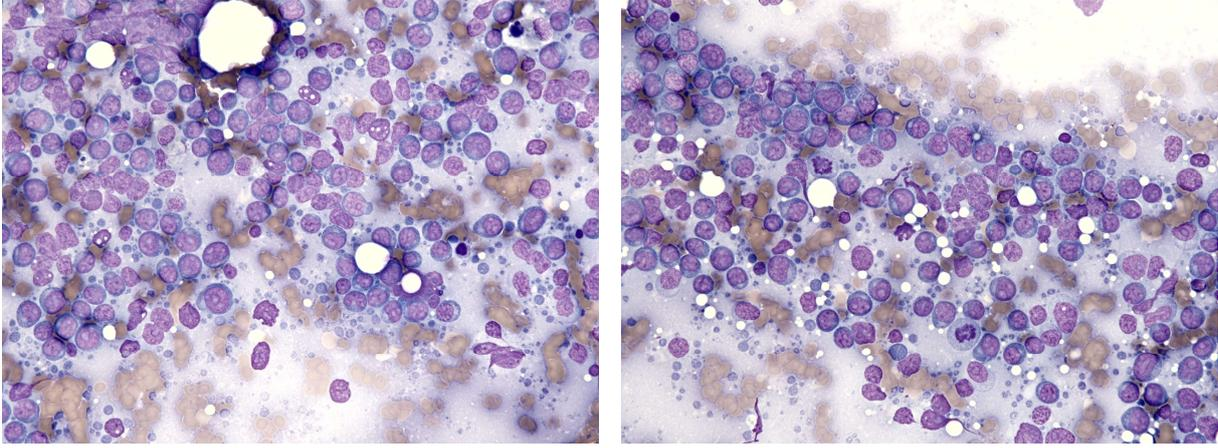

3

3

Caso #1

Gânglios linfáticos  

ICC em lâminas previamente coradas



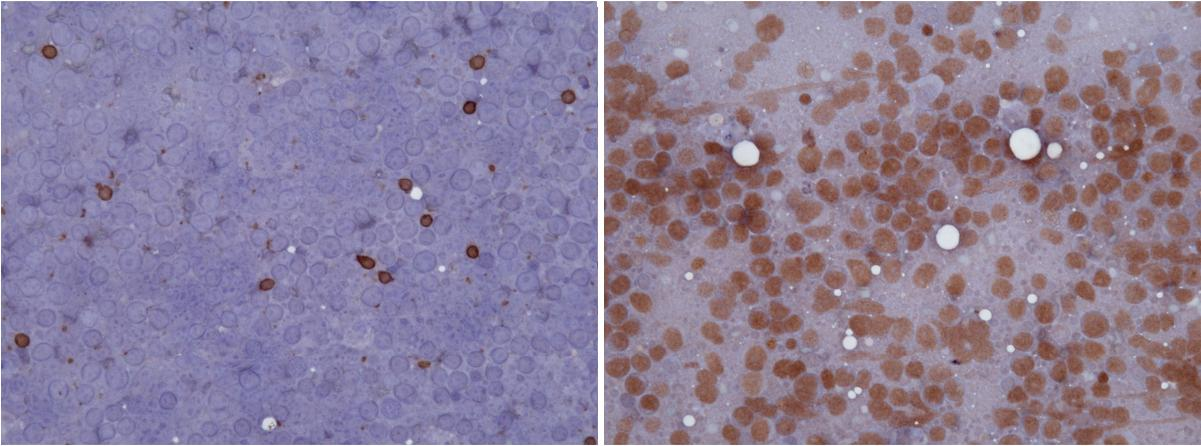

CD3 **Pax5**

4

4

Caso #1

Gânglios linfáticos



Cell tube (H&E)



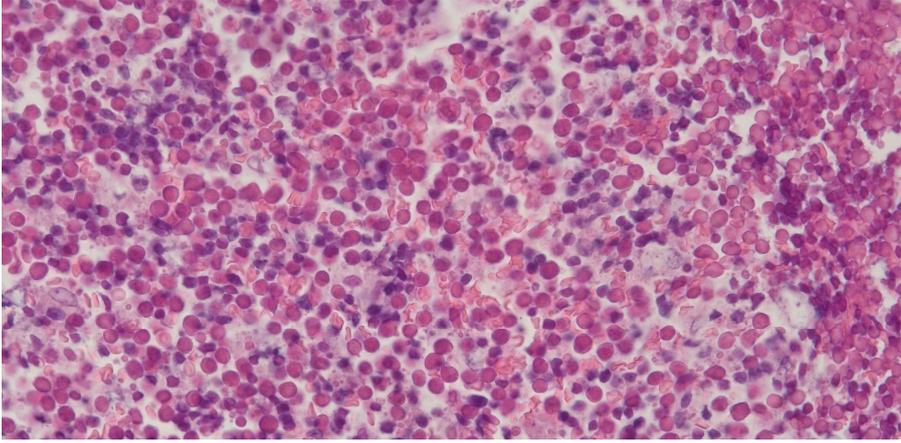

5

5

Caso #1

Gânglios linfáticos



CD3

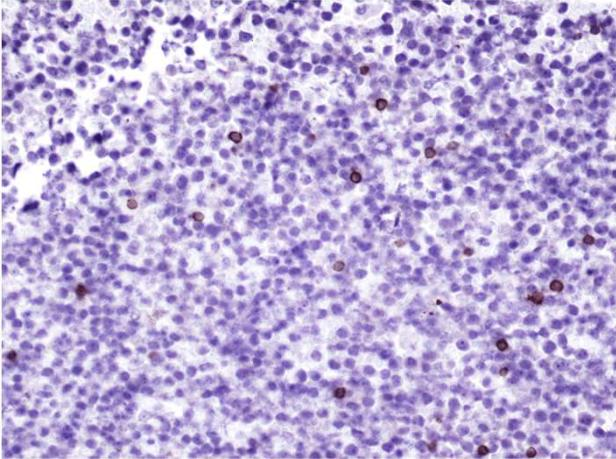

Pax5

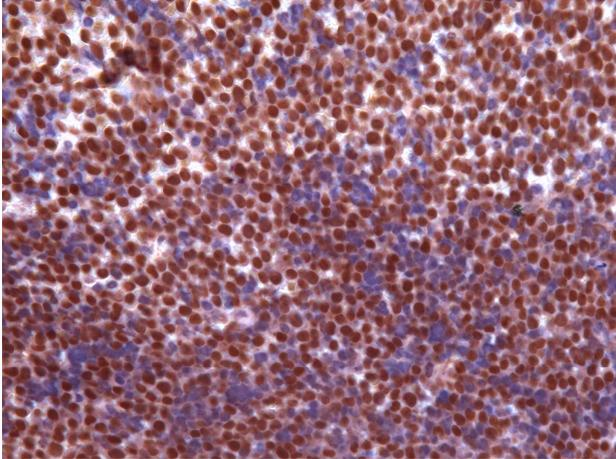

6

6

 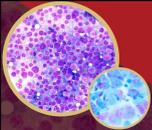 **Caso #1**

Gânglios linfáticos  

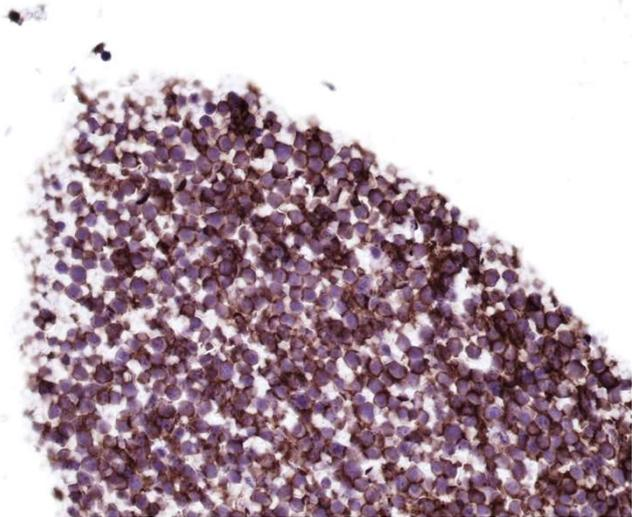

CD20

7

Caso #2

Gânglios linfáticos

euvg

8

8

 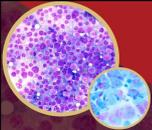 **Caso #2**

Gânglios linfáticos  

ICC em lâminas previamente coradas

 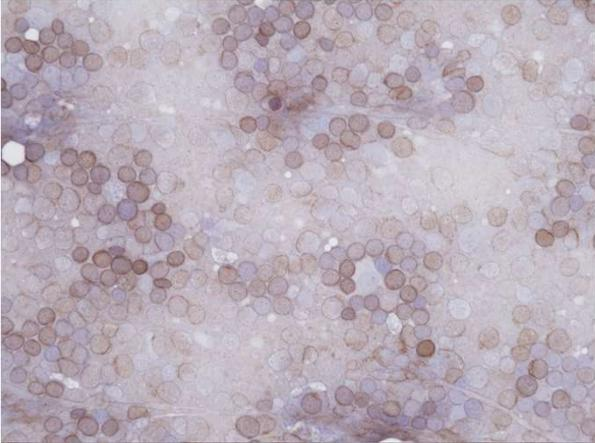 **CD3**

 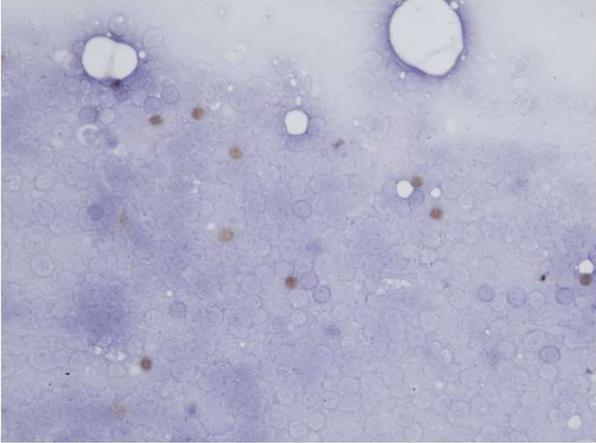 **Pax5**

9

9

 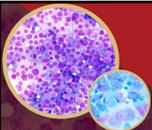 **Caso #2**

Gânglios linfáticos  

Cell tube

 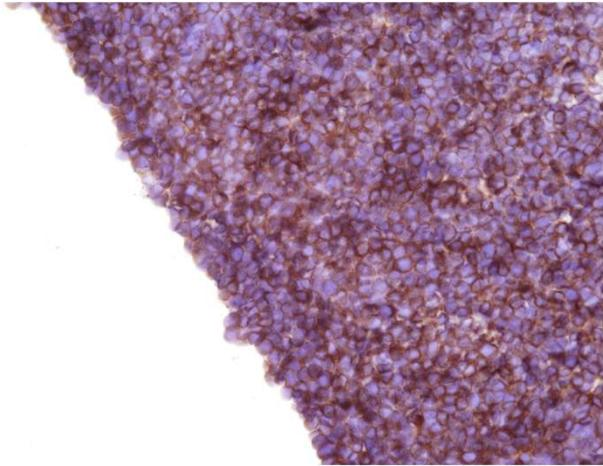 **CD3**

 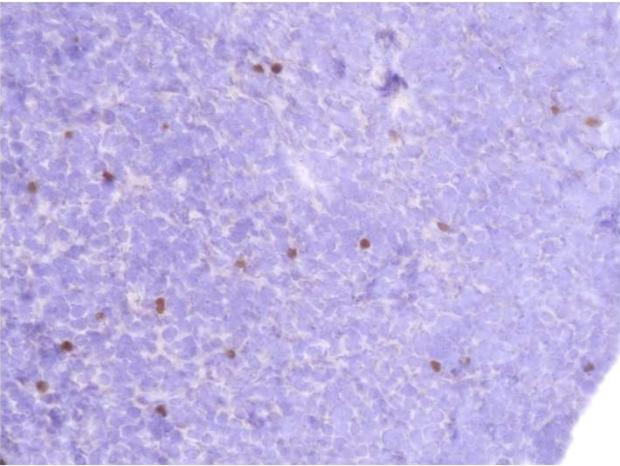 **Pax5**

10

10

Caso #3

Efusão pleural



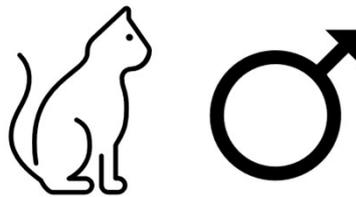

euvg

11

11

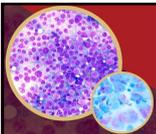

Caso #3

Efusão pleural

Citologia



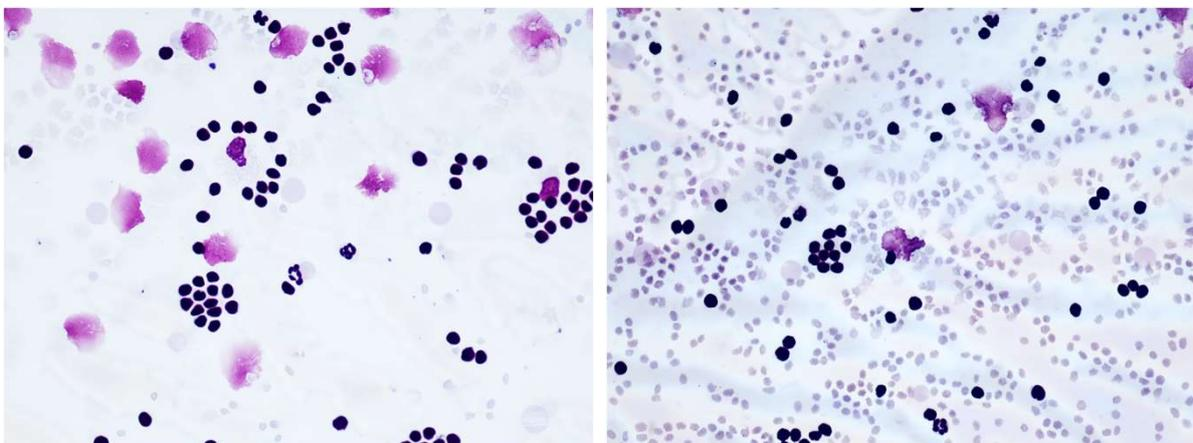

12

12

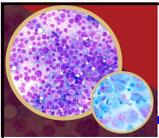

Caso #3

Efusão pleural



ICC em lâminas previamente coradas



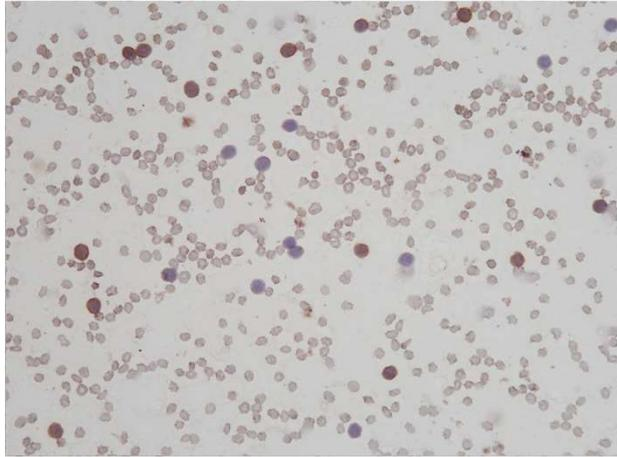

CD3



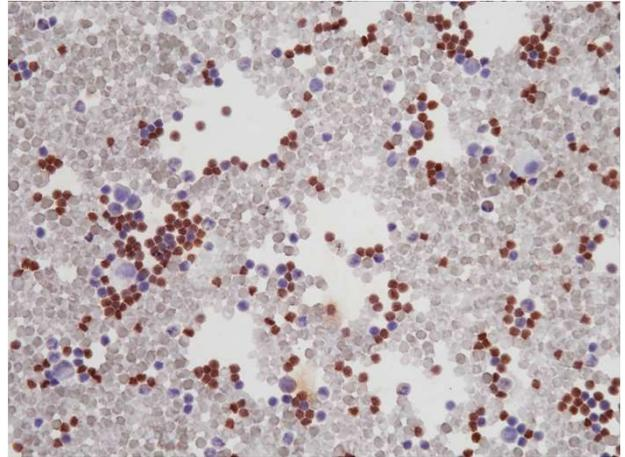

Pax5

13

13

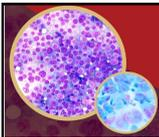

Caso #3

Efusão pleural



Cell tube



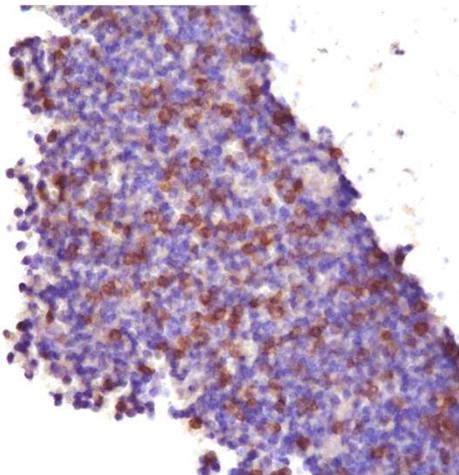

CD3



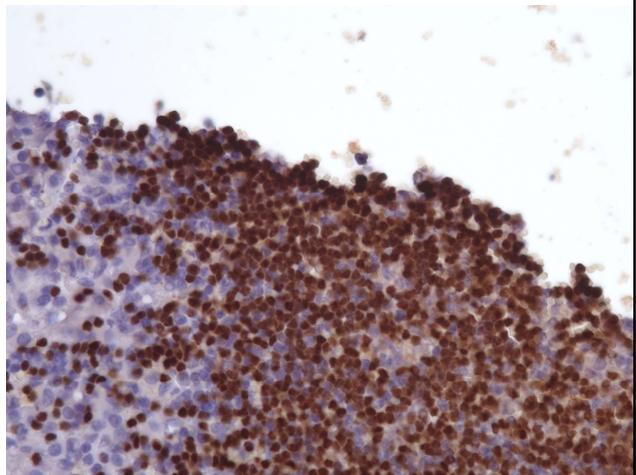

Pax5

14

14

Caso #4

Gânglios linfáticos



euvg

15

15

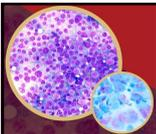

Caso #4

Gânglios linfáticos



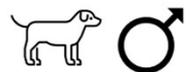

ICC em lâminas previamente coradas



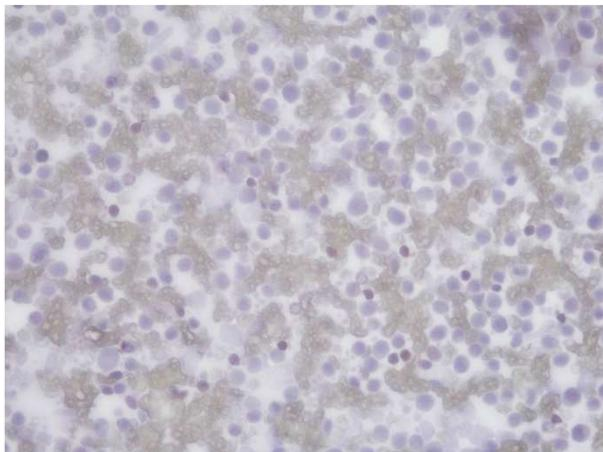

CD3



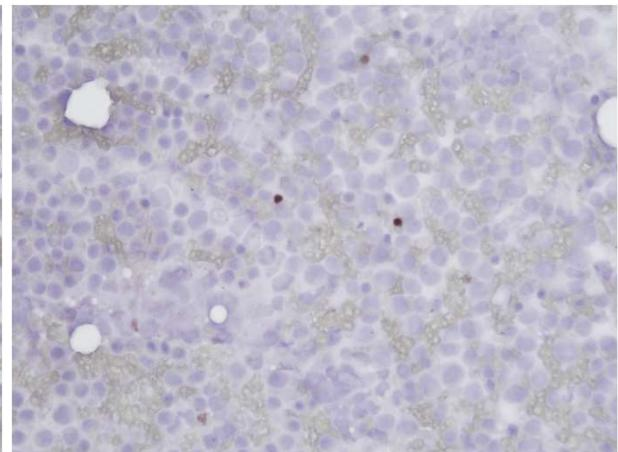

Pax5

16

16

Caso #4

Gânglios linfáticos  

Cell tube



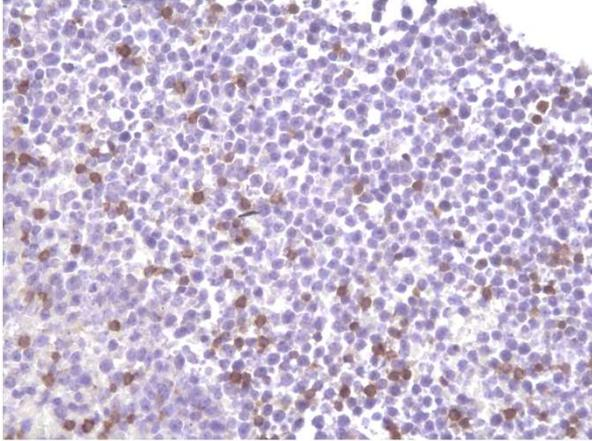

CD3



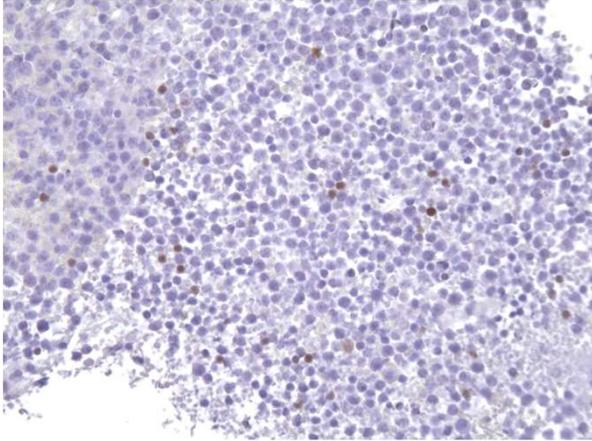

Pax5

17

17

Caso #4

Gânglios linfáticos  

Cell tube



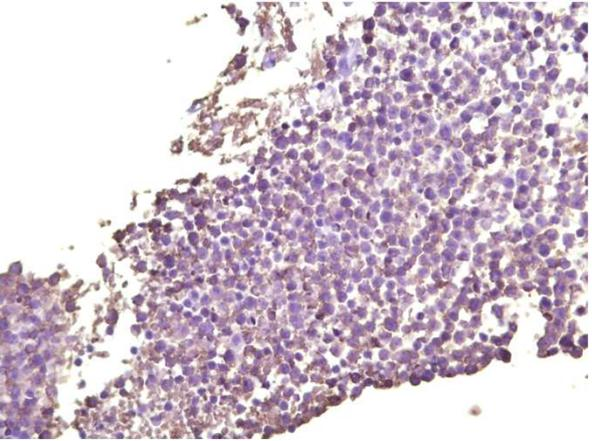

CD20

18

18

Caso #5

Gânglios linfáticos



euvg

19

19

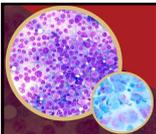

Caso #5

Gânglios linfáticos

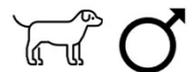

Citologia

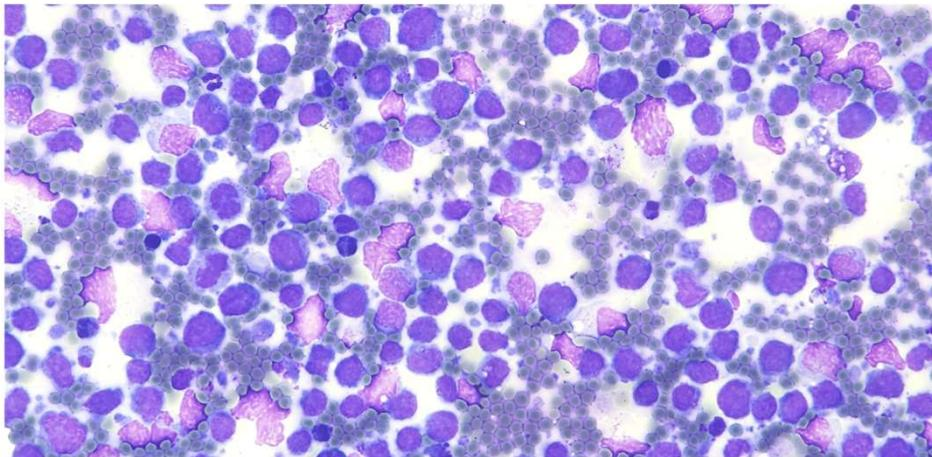

20

20

 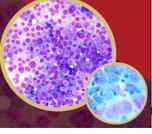 **Caso #5** Gânglios linfáticos  

Cell tube



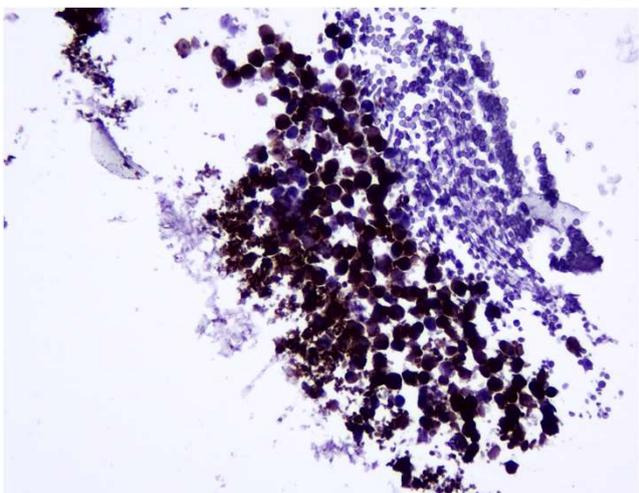

CD3



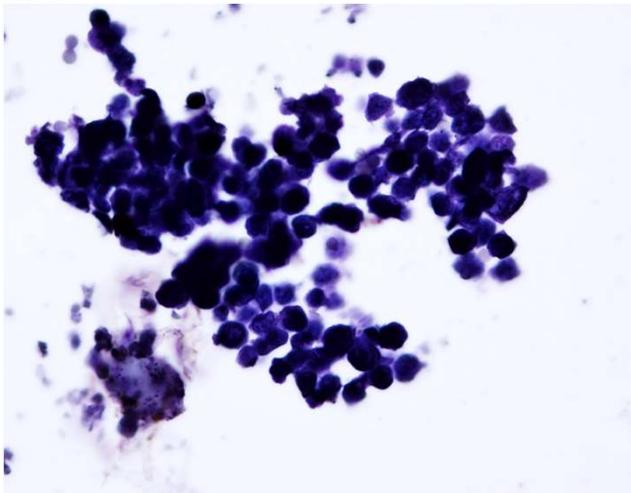

Pax5

21

21

 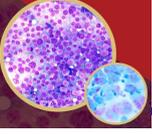 **Caso #5** Gânglios linfáticos  

Cell tube



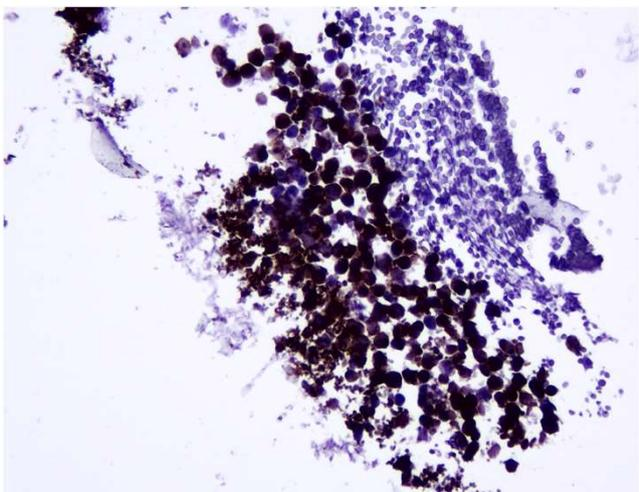

CD3



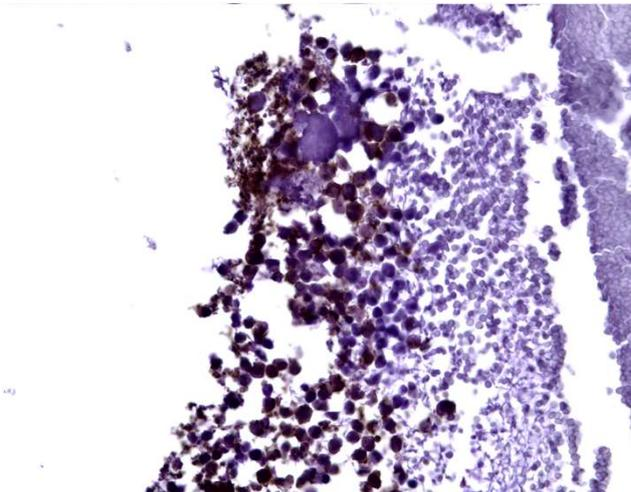

CD20

22

22

euvg

Obrigado

Marta Santos e Filipe Sampaio

  **PORTO**

  **ICBAS** INSTITUTO DE CIÊNCIAS
BIOQUÍMICAS DE SALGAR
**SCHOOL OF MEDICINE AND
BIOMEDICAL SCIENCES**